CENTRUL OFTALMOLOGIC
Prof.Dr. MUNTEANU

Centrul oftalmologic Prof. Dr. MUNTEANU
Oftalmologica SRL
Adresa: Str. 3 August 1919, nr.2, Timisoara
Tel.: 0256.496.336

Raport medical

07-12-2022

Pacient: **MILITARU ILIE ANDREI** Varsta: **23 ani** Sex: **M**
CNP: **1990404350017** Telefon: **0773895383** Localitate: **TIMISOARA**, Judet: **TIMIS**

Refractie

KR	**OD**	sf: +0.50	cyl:-0.50	ax: 167	**OS**	sf:+0.25	cyl:+0.25	ax:160	dp:70

AV fara corectie	**OD**	1.0; GREU	**OS** 1.0;
TIO NCT/Icare	**OD**	14.0 mmHg	**OS** 16.0 mmHg
Pol posterior	**AO**		
	OD	FORMATIUNE TUMORALA PEDICULATA PIGMENTATA CU DRUSEN MARE SUPRAIACENT, DIAM APROX. 6 MM, CU GROSIME PESTE 3 MM IN DREPTUL PNO, USOR INFERO-NAZAL.	**OS**
Ecografie	**OD**	UNGHI K +. FORMATIUNE PEDICULATA CU ICHID SUBRETINIAN.	**OS**

Diagnostic

OD: SUSPICIUNE MELANOM MALIGN COROIDIAN;

Recomandari

AFG IN 21 DECEMBRIE
RADIOGRAFIE PULMONARA FATA SI PROFIL; ECOGRAFIE ABDOMINALA;
RMN CU SDC CRANIU SI ORBITE (NEUROMED). INTERPRETARE CU ACCENT PE OBITA DREAPTA SI POSIBILA EXTINDERE INTRACRANIANA.

07.12.2022

Dr. Leila Al Barri

Dr. AL BARRI LEILA
medic rezident
oftalmologie

07 Dec 2022

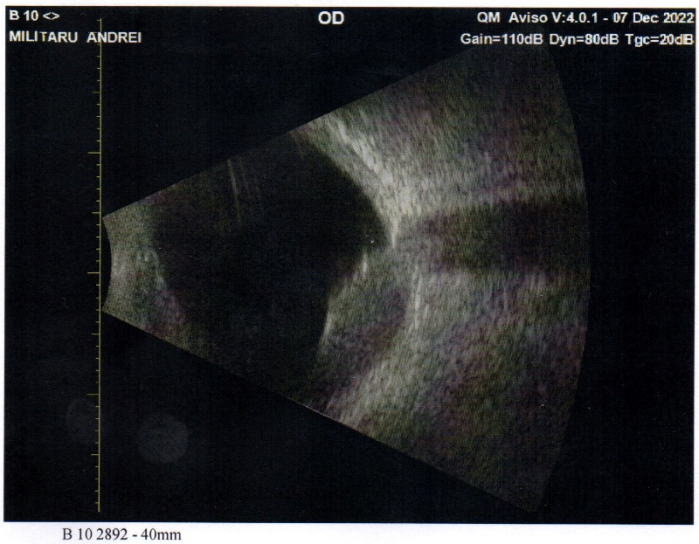
DR. AL BARRI LEILA

Dr. AL BARRI LEILA
medic rezident
oftalmologie

Patient: **MILITARU ANDREI** Id number:
Address:
Phone: Gender: Male Date of birth:

Eye: Right

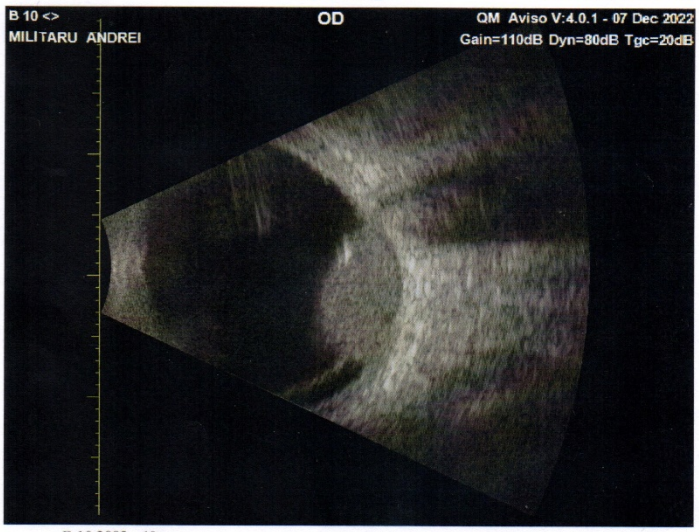
Exam date: 07 Dec 2022



B 10 2892 - 40mm
Gain=110dB Dyn=80dB Tgc=20dB

Eye: Right

Exam date: 07 Dec 2022



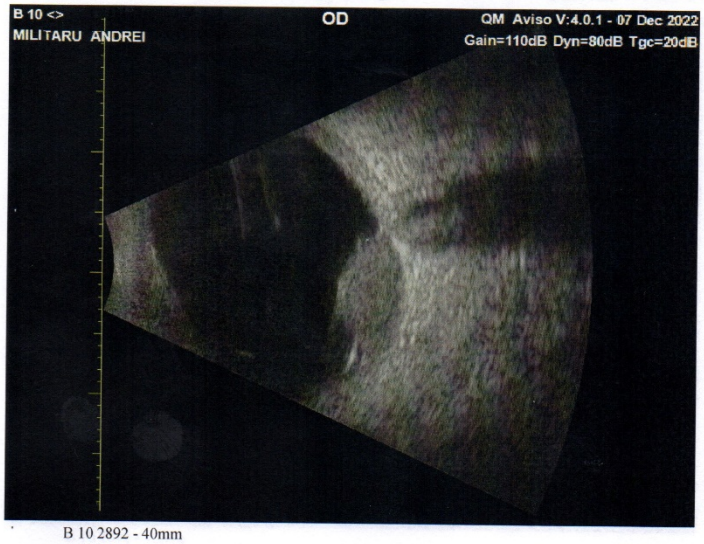
B 10 2892 - 40mm
Gain=110dB Dyn=80dB Tgc=20dB

DR. AL BARRI LEILA

Patient: **MILITARU ANDREI** Id number:
Address:
Phone: Gender: Male Date of birth:

Eye: Right

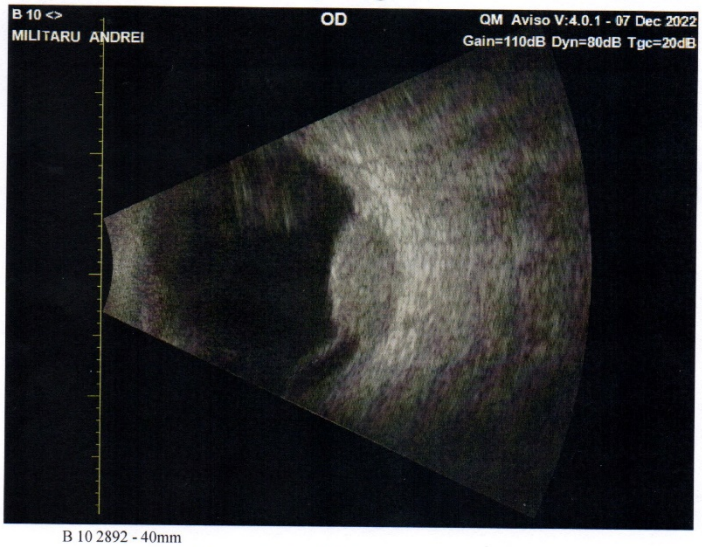
Exam date: 07 Dec 2022



B 10 2892 - 40mm
Gain=110dB Dyn=80dB Tgc=20dB

Eye: Right

Exam date: 07 Dec 2022



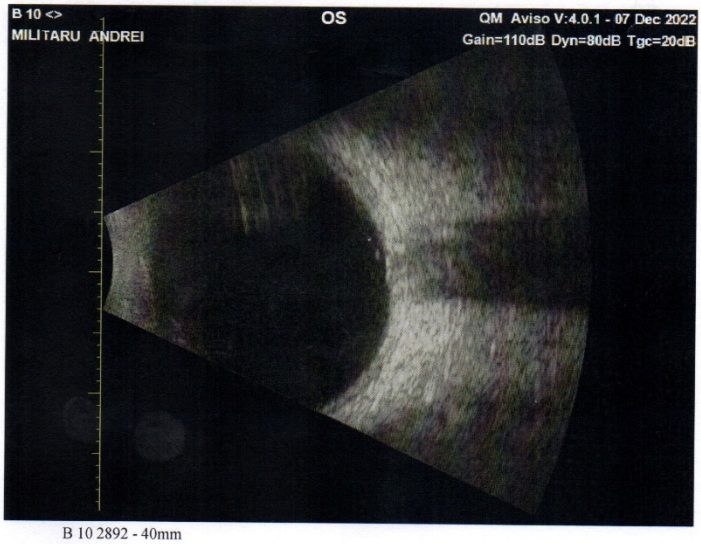
B 10 2892 - 40mm
Gain=110dB Dyn=80dB Tgc=20dB

DR. AL BARRI LEILA

Patient: **MILITARU ANDREI** Id number:
Address:
Phone: Gender: Male Date of birth:

Eye: Left

Exam date: 07 Dec 2022

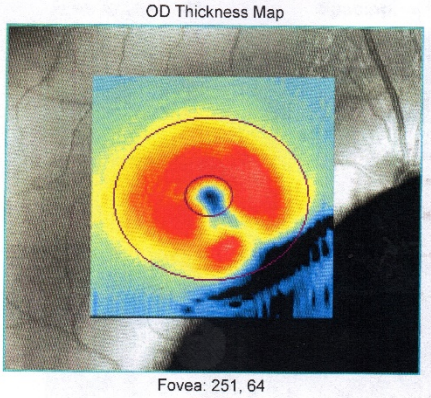


B 10 2892 - 40mm
Gain=110dB Dyn=80dB Tgc=20dB

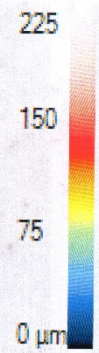
			OD	OS	
Name:	**Militaru, Ilie-Andrei**				
ID:	CZMI1244587057	Exam Date:	12/7/2022	12/7/2022	CZMI
DOB:	1/4/1999	Exam Time:	4:19 PM	4:21 PM	
Gender:	Male	Serial Number:	6000-13209	6000-13209	
Technician:	Operator, Cirrus	Signal Strength:	9/10	10/10	

Ganglion Cell OU Analysis: Macular Cube 512x128 — OD ● | ● OS

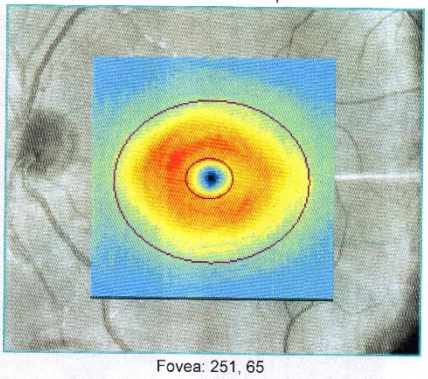
OD Thickness Map



Fovea: 251, 64



OS Thickness Map

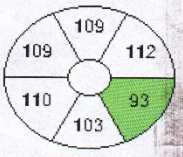


Fovea: 251, 65

OD Deviation Map

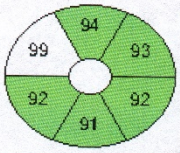


OD Sectors

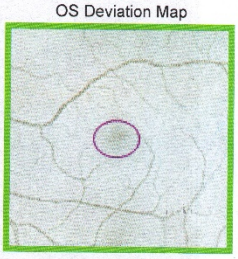




OS Sectors

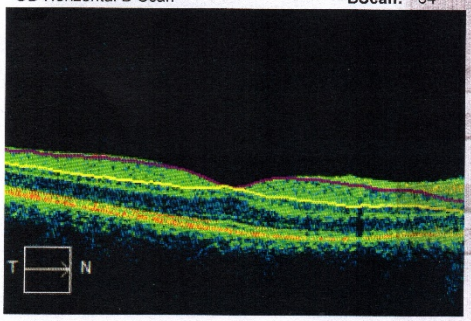


OS Deviation Map

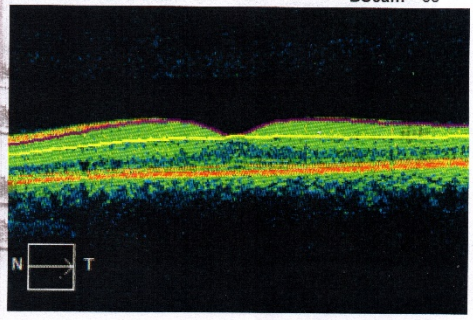


	OD µm	OS µm
Average GCL+IPL Thickness	106	94
Minimum GCL+IPL Thickness	66	94

OD Horizontal B-Scan — **BScan:** 64



OS Horizontal B-Scan — **BScan:** 65



Comments

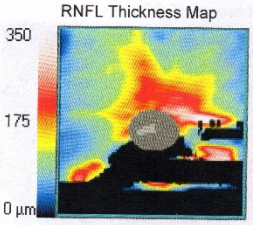
Doctor's Signature

SW Ver: 11.5.2.54532
Copyright 2020
Carl Zeiss Meditec, Inc
All Rights Reserved

			OD	OS	
Name:	**Militaru, Ilie-Andrei**				
ID:	CZMI1244587057	Exam Date:	12/7/2022	12/7/2022	CZMI
DOB:	1/4/1999	Exam Time:	4:20 PM	4:21 PM	
Gender:	Male	Serial Number:	6000-13209	6000-13209	
Technician:	Operator, Cirrus	Signal Strength:	6/10	10/10	

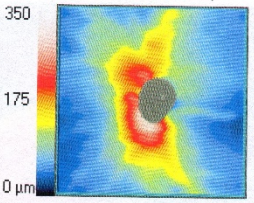
ONH and RNFL OU Analysis:Optic Disc Cube 200x200 OD ● | ● OS

RNFL Thickness Map

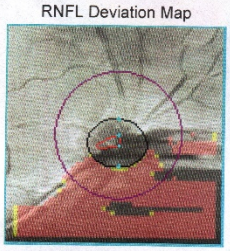


	OD	OS
Average RNFL Thickness	94 µm	104 µm
RNFL Symmetry	-16%	
Rim Area	1.66 mm²	1.36 mm²
Disc Area	1.84 mm²	1.36 mm²
Average C/D Ratio	0.31	0.10
Vertical C/D Ratio	0.18	0.16
Cup Volume	0.024 mm³	0.021 mm³

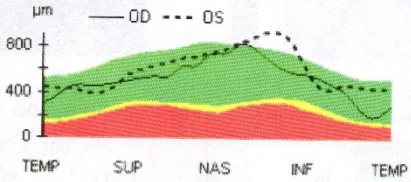
RNFL Thickness Map



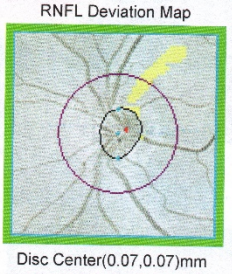
RNFL Deviation Map



Neuro-retinal Rim Thickness

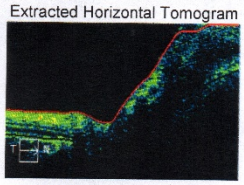


RNFL Deviation Map

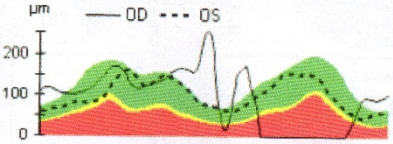


Disc Center(0.07,0.03)mm

Extracted Horizontal Tomogram

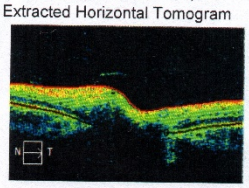


RNFL Thickness

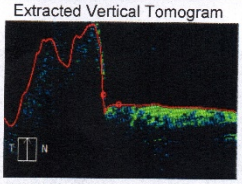


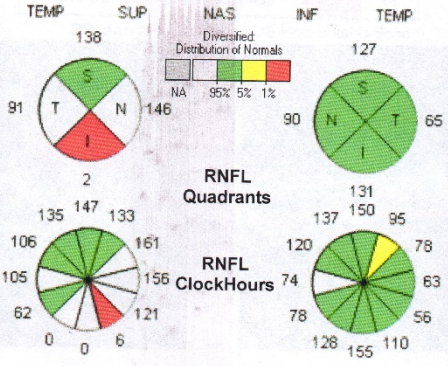
Disc Center(0.07,0.07)mm

Extracted Horizontal Tomogram

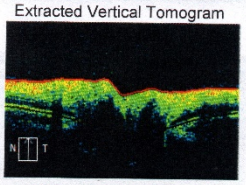


Extracted Vertical Tomogram

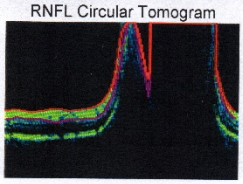




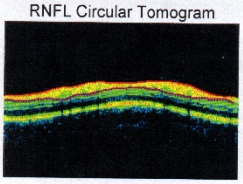
Extracted Vertical Tomogram



RNFL Circular Tomogram



RNFL Circular Tomogram



Comments	Doctor's Signature
Analysis Edited: 12/7/2022 4:22 PM	

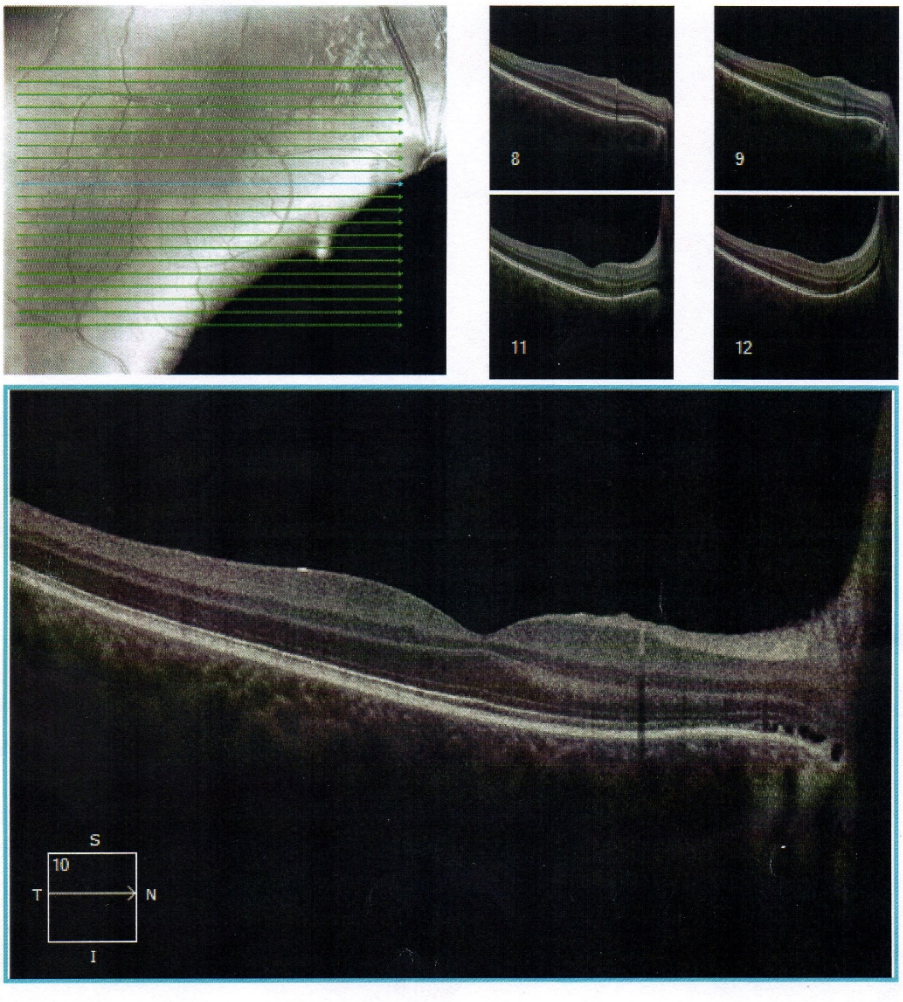
SW Ver: 11.5.2.54532
Copyright 2020
Carl Zeiss Meditec, Inc
All Rights Reserved

Name:	**Militaru, Ilie-Andrei**			
ID:	CZMI1244587057	Exam Date:	12/7/2022	CZMI
DOB:	1/4/1999	Exam Time:	4:19 PM	
Gender:	Male	Serial Number:	6000-13209	
Technician:	Operator, Cirrus	Signal Strength:	9/10	

High Definition Images: HD 21 Line

OD ● | ○ OS

Scan Angle: 0° **Spacing: 0.3 mm** **Length: 9 mm**



Comments

Doctor's Signature

Dr. AL BARRI LEILA
medic rezident
oftalmologie

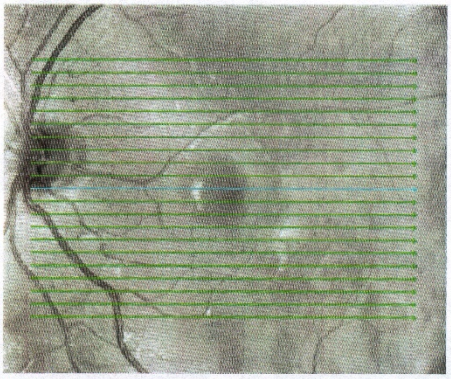
SW Ver: 11.5.2.54532
Copyright 2020
Carl Zeiss Meditec, Inc
All Rights Reserved

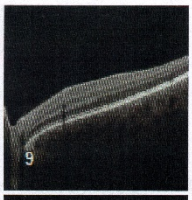
Name:	**Militaru, Ilie-Andrei**			
ID:	CZMI1244587057	Exam Date:	12/7/2022	CZMI
DOB:	1/4/1999	Exam Time:	4:21 PM	
Gender:	Male	Serial Number:	6000-13209	
Technician:	Operator, Cirrus	Signal Strength:	10/10	

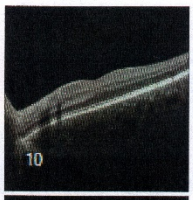
High Definition Images: HD 21 Line

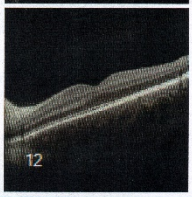
OD ○ | ● OS

Scan Angle: 0° **Spacing: 0.3 mm** **Length: 9 mm**

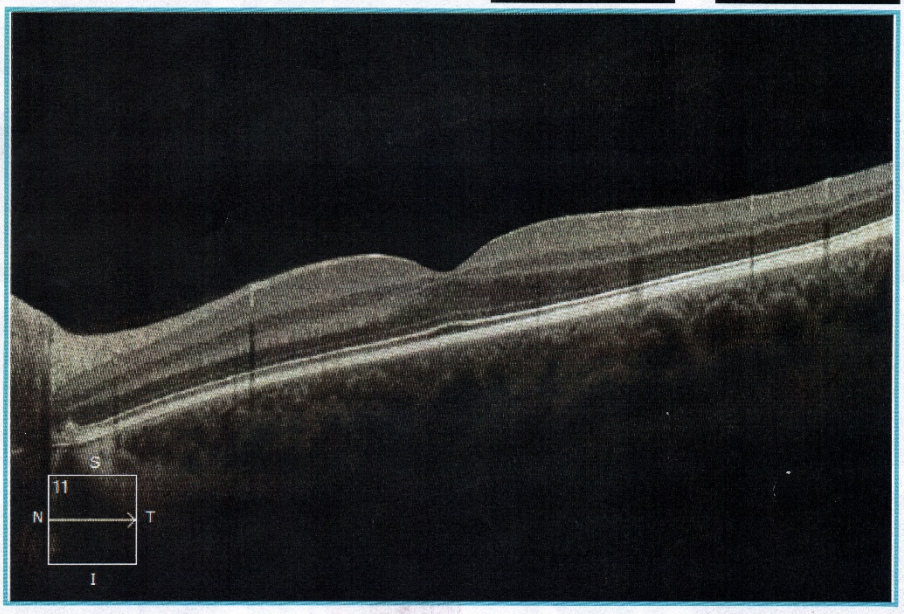












Comments

Doctor's Signature

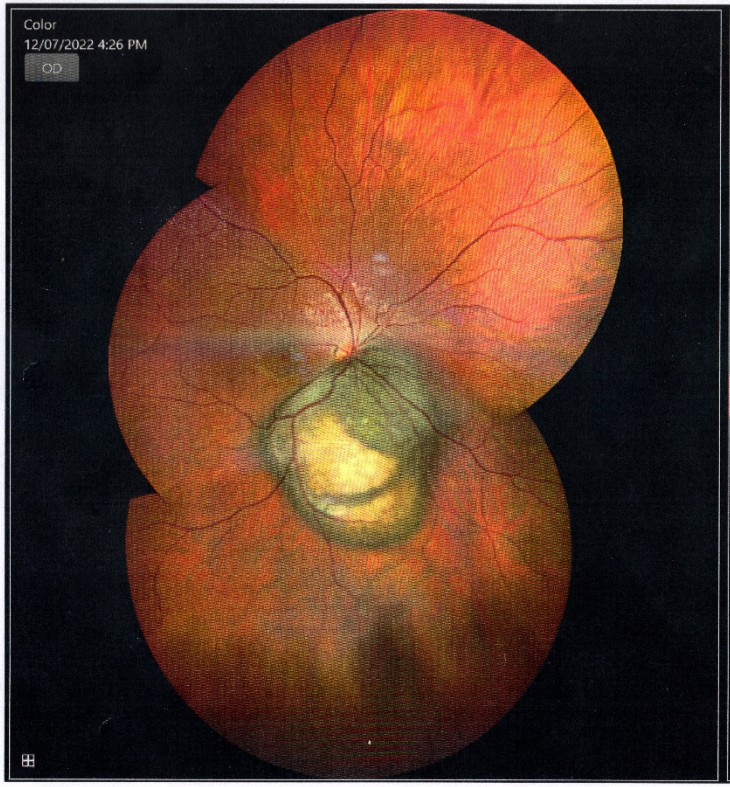
SW Ver: 11.5.2.54532
Copyright 2020
Carl Zeiss Meditec, Inc
All Rights Reserved

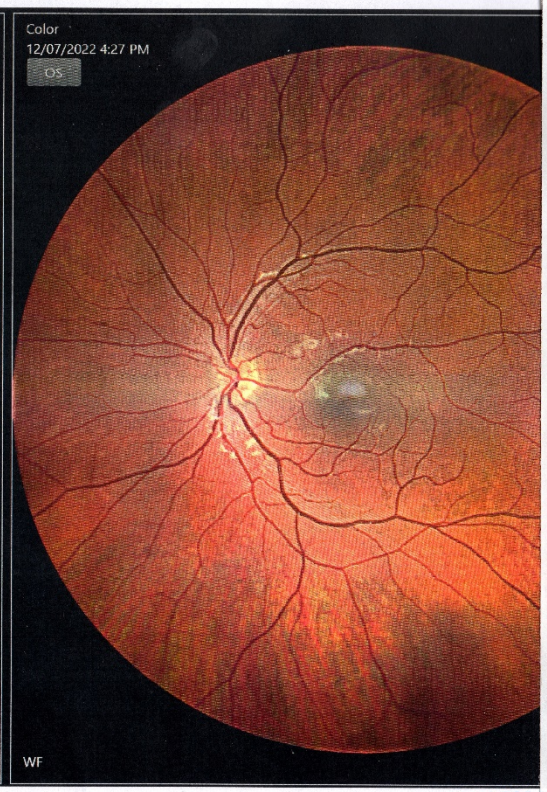
Patient	**Militaru, Ilie-Andrei**	Doctor	
Date of Birth	**04/04/1999**	Technician	
Patient ID	**2229435083**	Created	**12/07/2022 4:27 PM**
Gender	**Male**	Device	**CLARUS 700 v1.1**

CENTRUL OFTALMOLOGIC Prof. Dr. MUNTEANU

Centrul Oftalmologic P
Cabinet
Bulevardul 3 August 191
Timisoara
+40 256 496336
contact@profmunteanu.
http://www.profmuntean

VOD = 1 fc grau
VOS = 1 fc





NAME

07_DEC_2022 PM 05:15
NO. 9405
SN:5280825

REF. DATA
VD: 12.00 CYL: MIX

<R>	S	C	A
	+ 0.50	- 0.50	167
	+ 0.50	- 0.50	167
	+ 0.50	- 0.50	166
	+ 0.50	**- 0.50**	**167**
	S.E.	+ 0.25	

<L>	S	C	A
	+ 0.25	+ 0.25	161
	+ 0.25	+ 0.25	160
	+ 0.25	+ 0.25	159
	+ 0.25	**+ 0.25**	**160**
	S.E.	+ 0.50	

PD: 70

KRT. DATA

<R>	D	MM	A
H	41.25	8.18	176
V	42.75	7.90	86
AVG	42.00	8.04	
	CYL:	-1.50	176

<L>	D	MM	A
H	41.75	8.09	173
V	42.25	8.00	83
AVG	42.00	8.05	
	CYL:	-0.50	173

TONO. DATA

	mmHg		AVG.
R	14	14	14
L	14	17	16
	ADJ.		AVG.
R	14	14	14
L	14	17	16

PACH. DATA

	mm			AVG.
R	.540	.536	.537	.538
L	.539	.541	.537	.539

IOP ADJ FORMULA
A: 545 B: 500

TOPCON

Carl Zeiss Meditec | Template Version 01 05/2017 | - Copyright 2017 All rights reserved

Print Comment

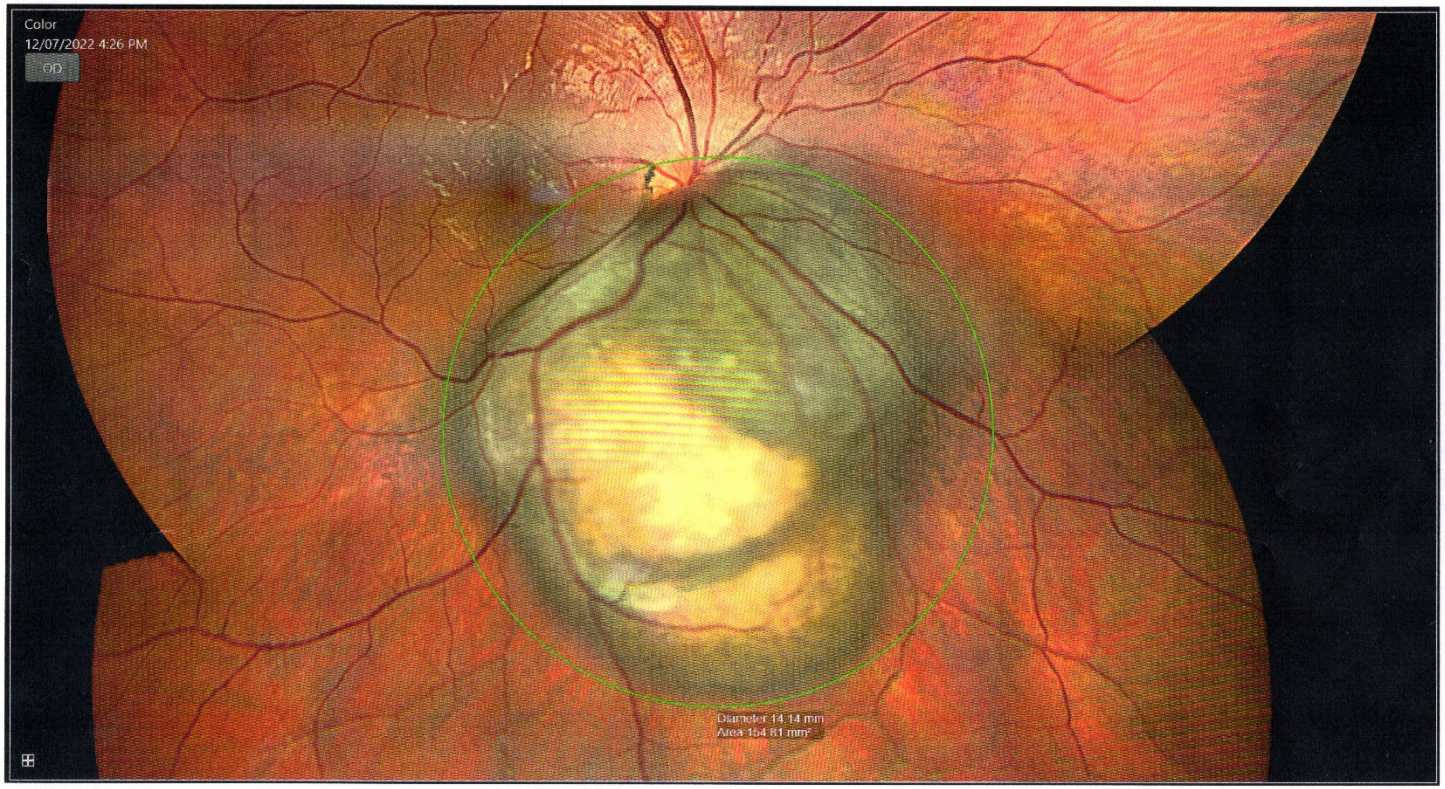
Signature

DR. AL BARRIL
medic rezident
oftalmologie

Patient	**Militaru, Ilie-Andrei**	Doctor	
Date of Birth	**04/04/1999**	Technician	
Patient ID	**2229435083**	Created	**12/07/2022 6:15 PM**
Gender	**Male**	Device	**CLARUS 700 v1.1**

CENTRUL OFTALMOLOGIC Prof. Dr. MUNTEANU

Centrul Oftalmologic Prof. Munteanu
Cabinet
Bulevardul 3 August 1919, nr. 2
Timisoara
+40 256 496336
contact@profmunteanu.ro
http://www.profmunteanu.ro



Carl Zeiss Meditec | Template Version 0.1 05/2017 | - Copyright 2017 All rights reserved

Print Comment

Signature

DR. AL BARRI LEILA
medic rezident
oftalmologie

ZEISS

Institution: Cabinet Oftalmologic Prof.Dr.Mihnea Munteanu

Patient: MILITARU, ILIE ANDREI
Date of birth: 04/04/1999
Patient No.:

ZEISS

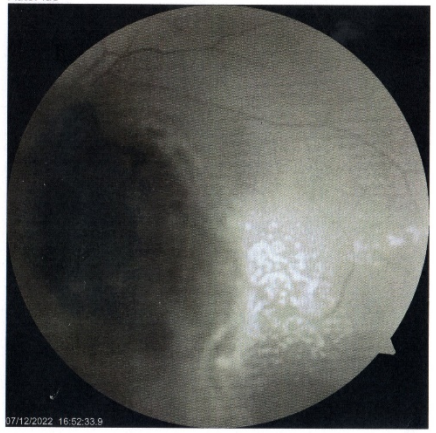
AutoFluo OD 30° 07/12/2022
AutoFluo



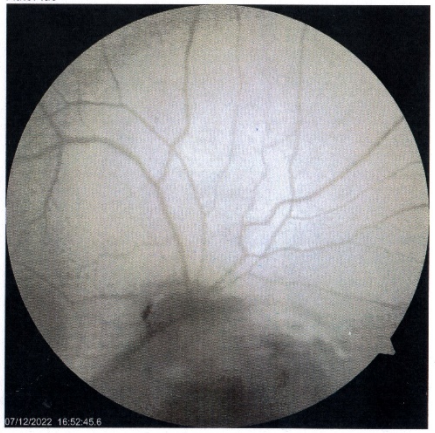
AutoFluo OD 45° 07/12/2022
AutoFluo



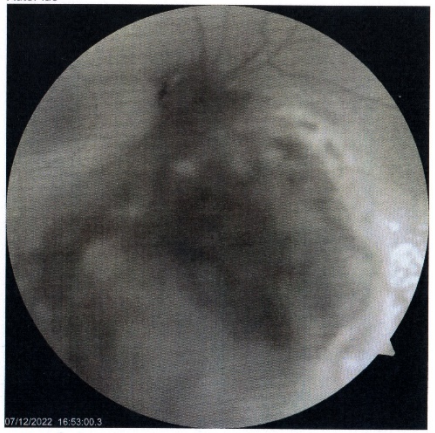
AutoFluo OD 45° 07/12/2022
AutoFluo



AutoFluo OD 45° 07/12/2022
AutoFluo



AutoFluo OD 45° 07/12/2022
AutoFluo

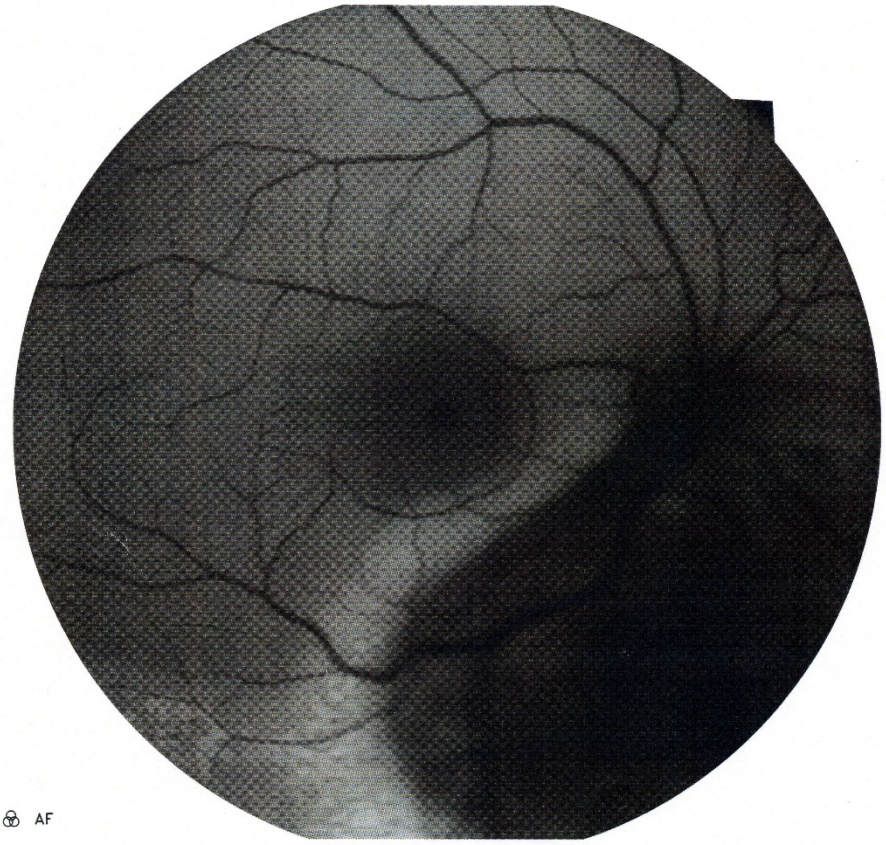


Ilie Andrei Militaru

1996/04/04

OD

2022/12/07, 17:44 | Pupil size: 5.9mm | Field: Central | Type: Autofluorescence



AF

BIOCLINICA | 30 ani

acreditat pentru
ANALIZE MEDICALE
RENAR
SR EN ISO 15189:2013
CERTIFICAT DE ACREDITARE
LM 511

BULETIN DE ANALIZA NR. 22C08T1388 din 08/12/2022

(00270)Bd-ul Dambovita #, recoltat: 08/12/2022 12:56, lucrat: Bioclinica SA, Laborator de analize medicale, Timisoara, B-dul Cetatii, Nr.53B

MILITARU ANDREI, 23 ani, M, TM, Timisoara, Ion Slavici, 63, CNP:1990404350017, tel: 0773895383

		VAL.BIOL.REF.	ANTECEDENT

Proteina C reactiva...

0,134 mg/dL	(<= 0,500)
1,34 mg/L	(<= 5,00)

Evaluarea raspunsului la terapia cu antibiotice:

CRP-ratio (raport) - concentratie zilnica CRP/concentratie CRP ziua 0

Interpretare:
Raspuns rapid ..... < 0,4 (ziua 4 de terapie)
Raspuns lent ..... Scadere continua si lenta a CRP-ratio
Raspuns bifazic ..... Scadere initiala < 0,8, urmata de crestere >= 0,8
Raspuns absent ..... >= 0,8

Conform studiilor de specialitate, scaderea rapida a CRP-ratio reprezinta un indicator al raspunsului favorabil la terapia cu antibiotice, mentinerea/cresterea CRP-ratio sugereaza o infectie refractara la tratament.

(ser, Turbidimetrie)

Fibrinogen...

3,60 g/L	(1,7 - 4,2)

(plasma citrat, Coagulare-Clauss)

Creatinina serica...

1,03 mg/dL	(0,60 - 1,10)
91 µmol/L	(53 - 97)

(ser, Spectrofotometrie)

Analizele si punctele de recoltare marcate (#) NU sunt acoperite de acreditare RENAR.
Pentru detalii suplimentare va rugam sa solicitati certificatul de acreditare la timisoara@bioclinica.ro.
Opiniile si interpretarile nu sunt acoperite de acreditarea RENAR.

VALIDAT

Dr. GAITĂ PÎRVAN CORINA
medic primar
medicină de laborator
Cod D15815

Synevo Romania SRL
B-dul Pache Protopopescu 81, Et.2,
Cam.3 Bucuresti
Telefon: 0256 200 039
Site: www.synevo.ro; C
Cod doc: F01-PG-15 v2.0

Punct recoltare:
Tim - Receptie Vladimirescu
Telefon: 0256 200 039
Adresa: Str. Splaiul Tudor Vladimirescu Nr. 10

acreditat pentru
ANALIZE MEDICALE
SR EN ISO 15189:2013
CERTIFICAT DE ACREDITARE
LM 048

Buletin analize medicale

Nume pacient:	Militaru
Prenume pacient:	Ilie Andrei
Data nasterii:	04/04/1999
CNP:	1990404350017
Varsta:	23 ani 8 luni
Sex:	M
Adresa:	
Telefon:	0773895383
Inregistrat la:	Tim - Receptie Vladimirescu

Cod de bare:	2101328535
Recoltat:	**Internal**
Numar cerere:	11003722022
Data inregistrarii:	08/12/2022
Data recoltarii:	08/12/2022 11:55
Data rezultat:	08/12/2022 15:37
Contract:	FFS Contract
Institutie:	

Valori in afara limitelor admise pentru varsta si sexul respectiv

	Denumire	Rezultat	UM	Interval de referinta
Biochimie				
LT	**Creatinina serica**			
	Ser / Metoda kinetica colorimetrica Jaffe/spectrofotometrie	**0.94**	mg/dL	< 1.2
LT	**Proteina C reactiva (CRP)**			
	Ser / Metoda imunoturbidimetrica	**0.15**	mg/dL	< 0.5
Hematologie				
LT	**Fibrinogen**			
	Plasma citrat / Metoda coagulometrica - Dade Thrombin (Sysmex CS-2000i)	**307**	mg/dL	170 - 420

Medic de laborator

.....

Dr. MIHAELA POTANG
medic primar
medicina de laborator
cod. C06523

Rezultat eliberat in: Laborator Timisoara

LT - Efectuat in:Laborator Timisoara, str.Str. Simion Barnutiu nr.21, Timisoara

**Activitatea de recoltare si examinarile marcate nu sunt acoperite de acreditarea RENAR. Pentru detalii suplimentare vă rugăm sa accesati site-ul www.renar.ro.*
Opiniile si interpretarile continute de prezentul raport nu sunt acoperite de acreditarea RENAR.

Este interzisa reproducerea partiala sau totala a buletinului de analize medicale. Rezultatele se vor interpreta in context clinic de catre medic.

Tiparit la: 12/9/2022 10:16:12AM

ANMCS
unitate aflată în PROCES DE ACREDITARE
CICLUL al II-lea

Centrul Medical „Sfânta Maria”
Str. Romulus nr. 62 Timişoara, jud. Timiş
J35/2356/2004 - CIF 16687408
Tel. 0256/201011

Certification body

SR EN ISO 9001:2015
Certificate/validity PCO-01-1095/25.11.2022
SR EN ISO 14001:2015
Certificate/validity PCO-02-1057/25.11.2022
SR ISO/IEC 27001:2018
Certificate/validity PCO-04-1009/25.11.2022
SR EN ISO 50001:2011
Certificate/validity PCO-03-1000/25.11.2022

E -mail magda.pascut@yahoo.com

ECOGRAFIE ABDOMINALA

NUME, PRENUME, VARSTA ***MILITARU ILIE-ANDREI, 23ani***
DATA Nr.reg.3340/08.12.2022

EXECUTANT – *Dr. Iuliana ALBULESCU*

FICAT marime normala, structura omogena, normoecogena.VP, CBP normale.

COLECIST normoton, nelocuit, cudat fundic

PANCREAS normal.

RINICHI DR dimensiuni, structura si IP normale.

RINICHI STG dimensiuni, structura si IP normale.

SPLINA marime, structura normale.

CONCLUZII ***Dischinezie biliara***

Va multumim!

Dr. ALBULESCU IULIANA-ROXANA
medic specialist
radiologie-imagistică medicală
Cod 141434

Centrul Medical „Sfânta Maria”
Str. Romulus nr. 62 Timişoara, jud. Timiş
J35/2356/2004 - CIF 16687408
Tel. 0256/201011

ANMCS unitate aflată în PROCES DE ACREDITARE CICLUL al II-lea

SR EN ISO 9001:2015 Certificate/validity PCO-01-1095/25.11.2022
SR EN ISO 14001:2015 Certificate/validity PCO-02-1057/25.11.2022
SR ISO/IEC 27001:2018 Certificate/validity PCO-04-1009/25.11.2022
SR EN ISO 50001:2011 Certificate/validity PCO-03-1000/25.11.2022

E -mail magda.pascut@yahoo.com

RADIOGRAFIE TORACICA

NUME, PRENUME, VARSTA ***MILITARU ILIE-ANDREI, 23ani***
DATA Nr.reg.3340/08.12.2022

EXECUTANT – *As. Eugenia DRAGHIEA*

CORD normal.

AORTA normala.

PULMON minim desen peribronhovascular medio-bazal bilateral

Va multumim!

Dr. ALBULESCU IULIANA-ROXANA
medic specialist
radiologie-imagistică medicală
Cod.F41434

CENTRUL OFTALMOLOGIC
Prof.Dr. MUNTEANU

Centrul oftalmologic Prof. Dr. MUNTEANU
Oftalmologica SRL
Adresa: Str. 3 August 1919, nr.2, Timisoara
Tel.: 0256.496.336

Raport medical

14-12-2022

Pacient: **MILITARU ILIE ANDREI** Varsta: **23 ani** Sex: **M**
CNP: **1990404350017** Telefon: **0773895383** Localitate: **TIMISOARA**, Judet: **TIMIS**

Refractie

KR	**OD**	sf:	cyl:+0.75	ax: 82	**OS**	sf:+0.50	cyl:+0.25	ax:161	dp:
AV fara corectie	**OD**	0.9; 1 GREU PARTIAL			**OS**	1.0;			
Simtul cromatic	**OD**	NORMAL			**OS**	NORMAL			
TIO NCT/Icare	**OD**	13.7 mmHg			**OS**	19.3 mmHg			
AFG	**OD**	MELANOM MALIGN COROIDIAN CU DUBLA VASCULARIZATIE PREZENTA. REC: BRAHITERAPIE			**OS**				

Diagnostic

OD: SUSPICIUNE MELANOM MALIGN COROIDIAN;

Recomandari SECOND OPINION FOR BRACHYTHERAPY UNIVERSITY HOSPITAL ESSEN, GERMANY, DEPARTMENT OF OPHTHALMOLOGY

14.12.2022

prof.univ.dr.habil. Mihnea Munteanu
Medic primar oftalmolog doctor in stiinte medicale

Prof. Dr. MUNTEANU MIHNEA
medic primar oftalmolog
doctor în științe medicale
cod 922678

			OD	OS	
Name:	**Militaru, Ilie-Andrei**				
ID:	CZMI1310849771	Exam Date:	12/14/2022	12/14/2022	Centrul Oftalmologic Dr. Munt
DOB:	4/4/1999	Exam Time:	4:50 PM	4:53 PM	
Gender:	Male	Serial Number:	5000-8043	5000-8043	
Technician:	Operator, Cirrus	Signal Strength:	4/10	9/10	

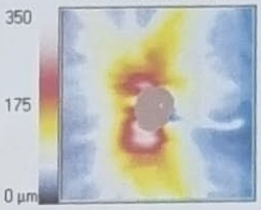
ONH and RNFL OU Analysis:Optic Disc Cube 200x200 OD ● | ● OS

RNFL Thickness Map



	OD	OS
Average RNFL Thickness	87 µm	105 µm
RNFL Symmetry	-7%	
Rim Area	2.23 mm²	1.39 mm²
Disc Area	3.29 mm²	1.40 mm²
Average C/D Ratio	0.55	0.11
Vertical C/D Ratio	0.48	0.16
Cup Volume	0.127 mm³	0.001 mm³

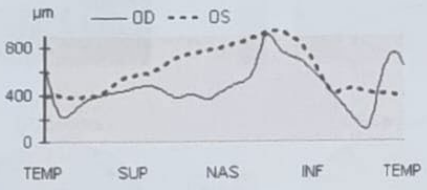
RNFL Thickness Map



RNFL Deviation Map



Neuro-retinal Rim Thickness

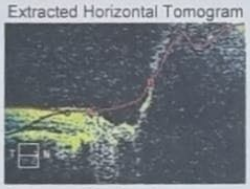


RNFL Deviation Map

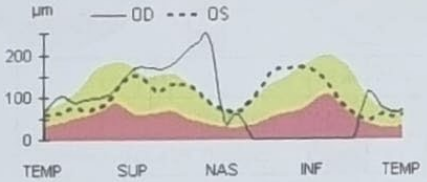


Disc Center(-0.03,-0.05)mm

Extracted Horizontal Tomogram

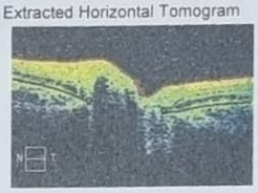


RNFL Thickness

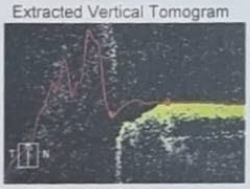


Disc Center(-0.02,0.00)mm

Extracted Horizontal Tomogram

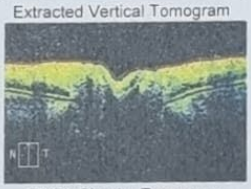


Extracted Vertical Tomogram

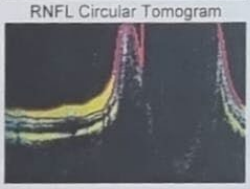


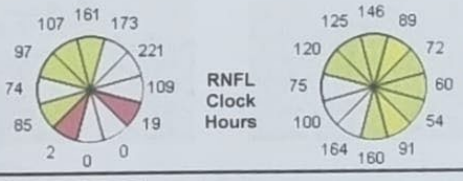


Extracted Vertical Tomogram

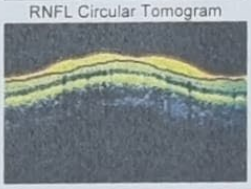


RNFL Circular Tomogram





RNFL Circular Tomogram



Comments

Analysis Edited: 12/14/2022 4:56 PM

Doctor's Signature

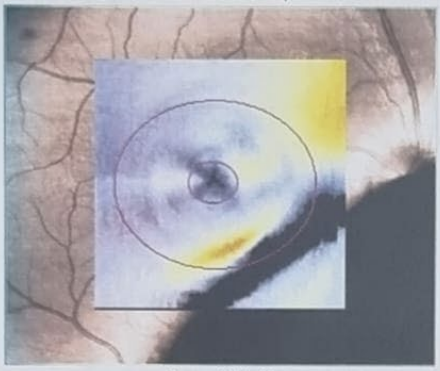
Prof. Dr. MUNTEANU MIHNEA
medic primar oftalmolog
Cod 922678

Cirrus
SW Ver: 10.0.0.14618
Copyright 2016
Carl Zeiss Meditec, Inc
All Rights Reserved

			OD	OS	
Name:	**Militaru, Ilie-Andrei**				
ID:	CZMI1310849771	Exam Date:	12/14/2022	12/14/2022	Centrul Oftalmologic Dr. Munt
DOB:	4/4/1999	Exam Time:	4:50 PM	4:53 PM	
Gender:	Male	Serial Number:	5000-8043	5000-8043	
Technician:	Operator, Cirrus	Signal Strength:	7/10	10/10	

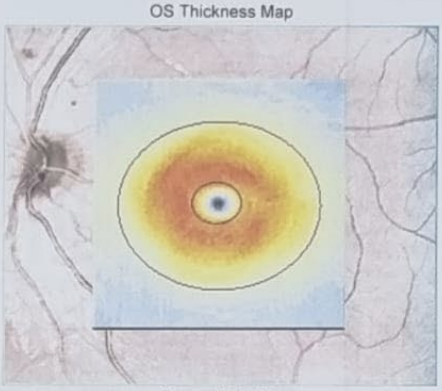
Ganglion Cell OU Analysis: Macular Cube 512x128 — OD ● | ● OS

OD Thickness Map



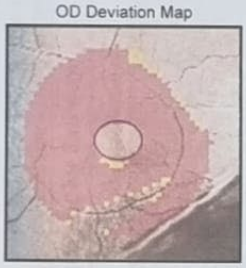
Fovea: 244, 63

OS Thickness Map

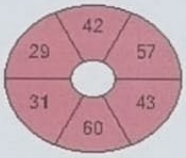


Fovea: 254, 64

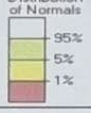
OD Deviation Map



OD Sectors



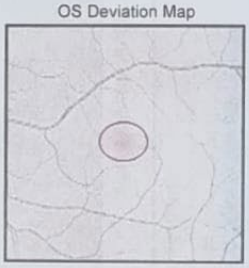
Diversified Distribution of Normals



OS Sectors

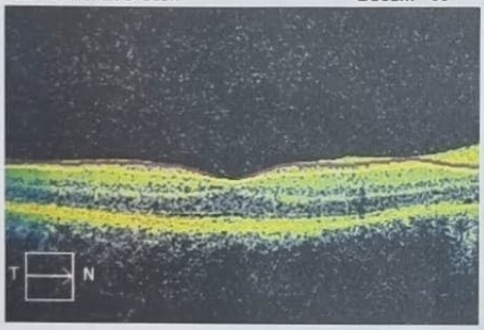


OS Deviation Map

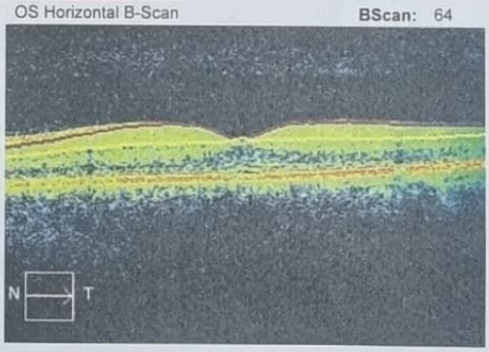


	OD µm	OS µm
Average GCL + IPL Thickness	44	93
Minimum GCL + IPL Thickness	23	94

OD Horizontal B-Scan — **BScan:** 63



OS Horizontal B-Scan — **BScan:** 64



Comments

Doctor's Signature

Prof. Dr. MONTEANU MIHNEA
medic primar oftalmolog
doctor in stiinte medicale
cod 922670

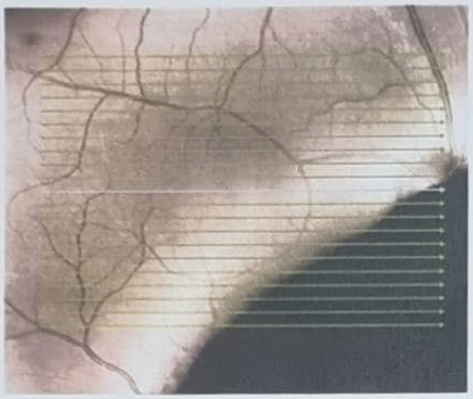
Cirrus
SW Ver: 10.0.0.14618
Copyright 2016
Carl Zeiss Meditec, Inc
All Rights Reserved

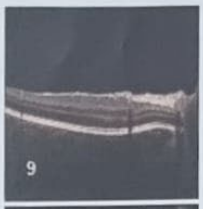
Name:	**Militaru, Ilie-Andrei**			
ID:	CZMI1310849771	Exam Date:	12/14/2022	Centrul Oftalmologic Dr. Munt
DOB:	4/4/1999	Exam Time:	4:50 PM	
Gender:	Male	Serial Number:	5000-8043	
Technician:	Operator, Cirrus	Signal Strength:	7/10	

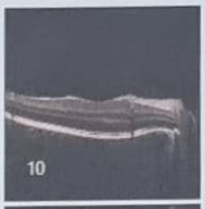
High Definition Images: HD 21 Line

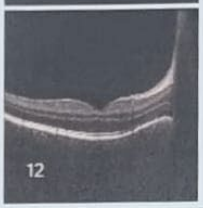
OD ● | ○ OS

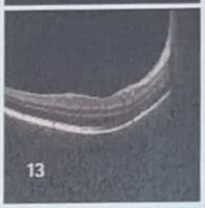
Scan Angle: 0° **Spacing:** 0.3 mm **Length:** 9 mm

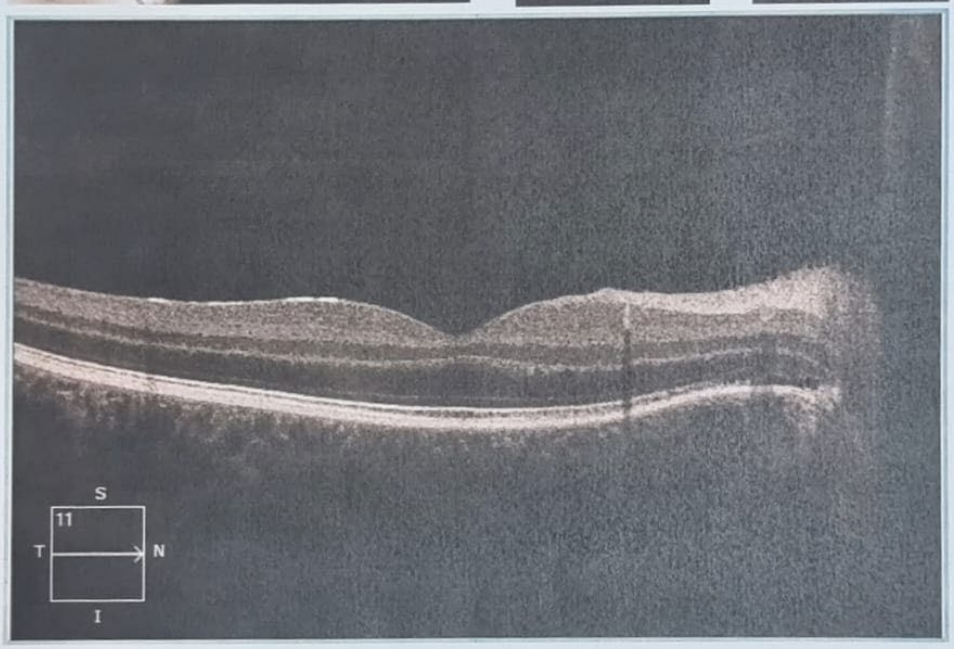












Comments

Doctor's Signature

Prof. Dr. MUNTEANU MIHNEA
medic primar oftalmolog
doctor in stiinte medicale
cod 922676

Cirrus
SW Ver: 10.0.0.14618
Copyright 2016
Carl Zeiss Meditec, Inc
All Rights Reserved

Patient	**Militaru, Ilie-Andrei**	Doctor		**Centrul Oftalmologic Prof. Munteanu**
Date of Birth	**04/04/1999**	Technician		Cabinet
Patient ID	**2229435083**	Created	**12/14/2022 8:52 PM**	Bulevardul 3 August 1919, nr. 2
Gender	**Male**	Device	**CLARUS 700 v1.1**	Timisoara
				+40 256 496336
				contact@profmunteanu.ro
				http://www.profmunteanu.ro

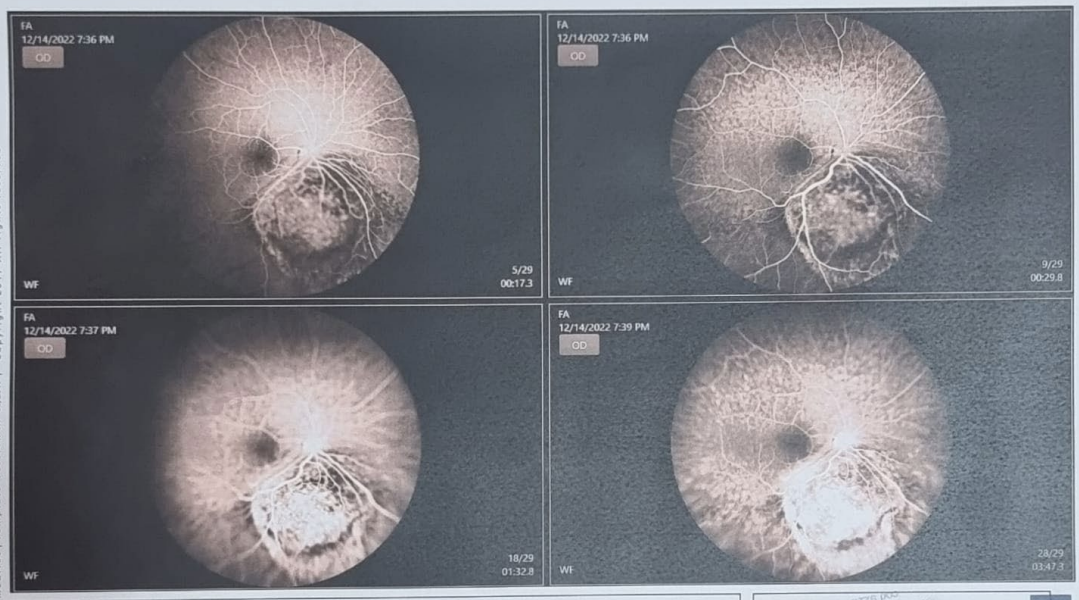


Print Comment

Signature

Carl Zeiss Meditec | Template Version 0.1 05/2017 | - Copyright 2017 All rights reserved

Patient	**Militaru, Ilie-Andrei**	Doctor		**Centrul Oftalmologic Prof. Munteanu**
Date of Birth	**04/04/1999**	Technician		Cabinet
Patient ID	**2229435083**	Created	**12/14/2022 8:49 PM**	Bulevardul 3 August 1919, nr. 2
Gender	**Male**	Device	**CLARUS 700 v1.1**	Timisoara
				+40 256 496336
				contact@profmunteanu.ro
				http://www.profmunteanu.ro



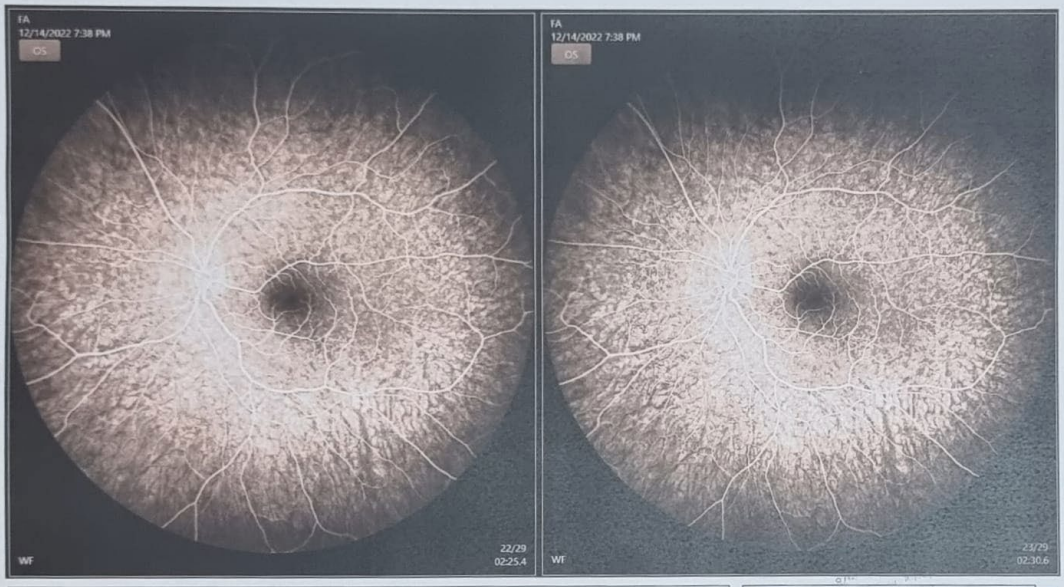
Print Comment

Signature

Carl Zeiss Meditec | Template Version 0.1 05/2017 | - Copyright 2017 All rights reserved

Patient	**Militaru, Ilie-Andrei**	Doctor	
Date of Birth	**04/04/1999**	Technician	
Patient ID	**2229435083**	Created	**12/14/2022 8:50 PM**
Gender	**Male**	Device	**CLARUS 700 v1.1**

Centrul Oftalmologic Prof. Munteanu
Cabinet
Bulevardul 3 August 1919, nr. 2
Timisoara
+40 256 496336
contact@profmunteanu.ro
http://www.profmunteanu.ro



Carl Zeiss Meditec | Template Version 01 04/2017 | - Copyright 2017 All rights reserved

Print Comment

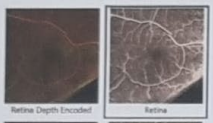
Signature

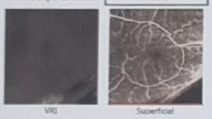
CLARUS 700 Version 1.1 Created 12/14/2022 8:50 PM by Administrator, Device

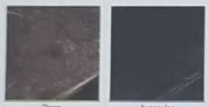
Name:	**Militaru, Ilie-Andrei**		**OD**	Centrul Oftalmologic Dr. Muntea
ID:	CZMI1310849771	Exam Date:	12/14/2022	
DOB:	4/4/1999	Exam Time:	4:52 PM	
Gender:	Male	Serial Number:	5000-8043	
Technician:	Operator, Cirrus	Signal Strength:	5/10	

Angiography Analysis : Angiography 6x6 mm

OD ● | ○ OS



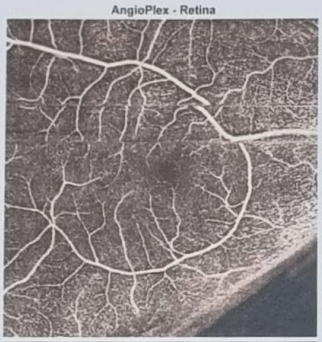








AngioPlex - Retina





Slice: 175 Top: ILM Bottom: RPEFit-70µ

Structure - Retina

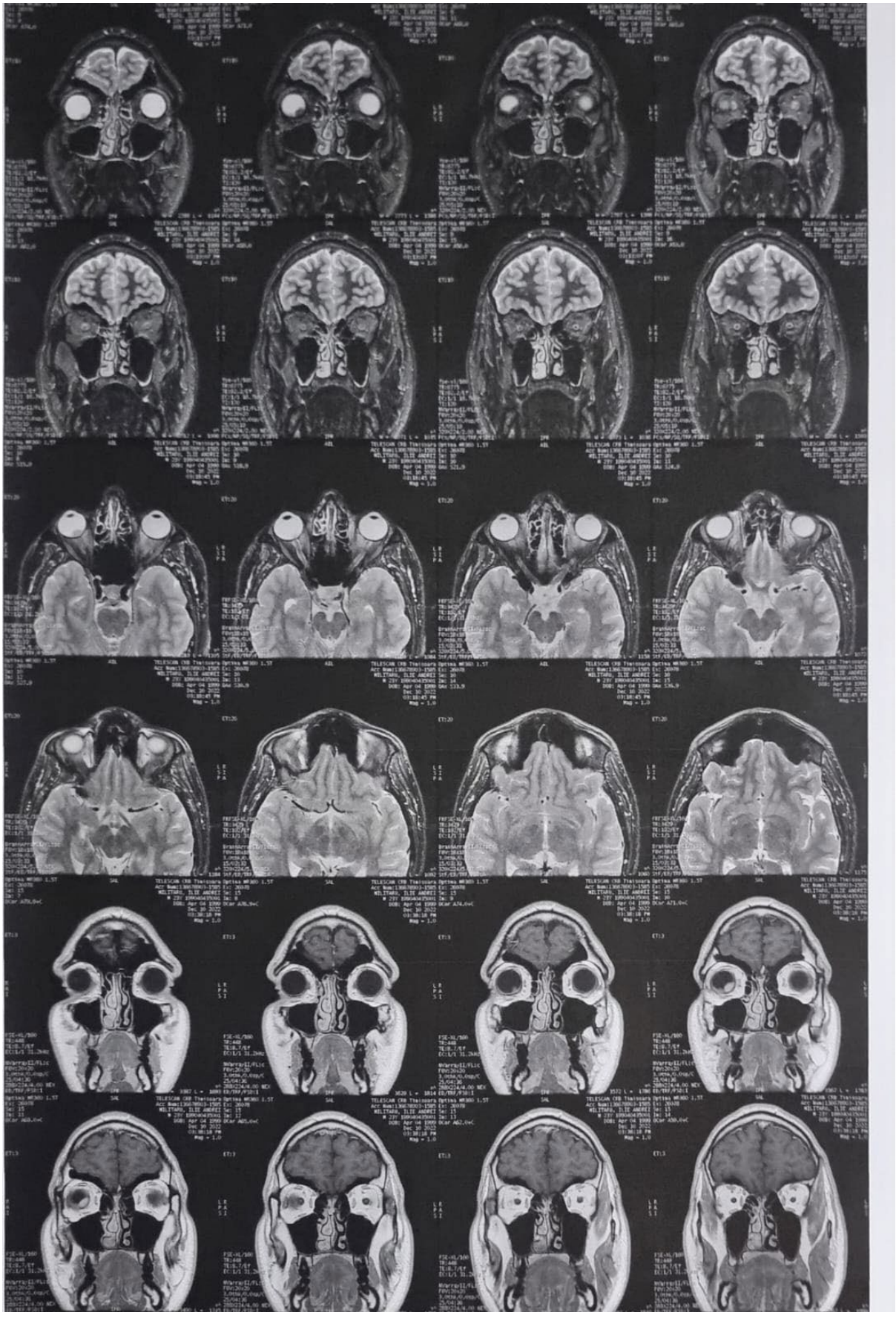


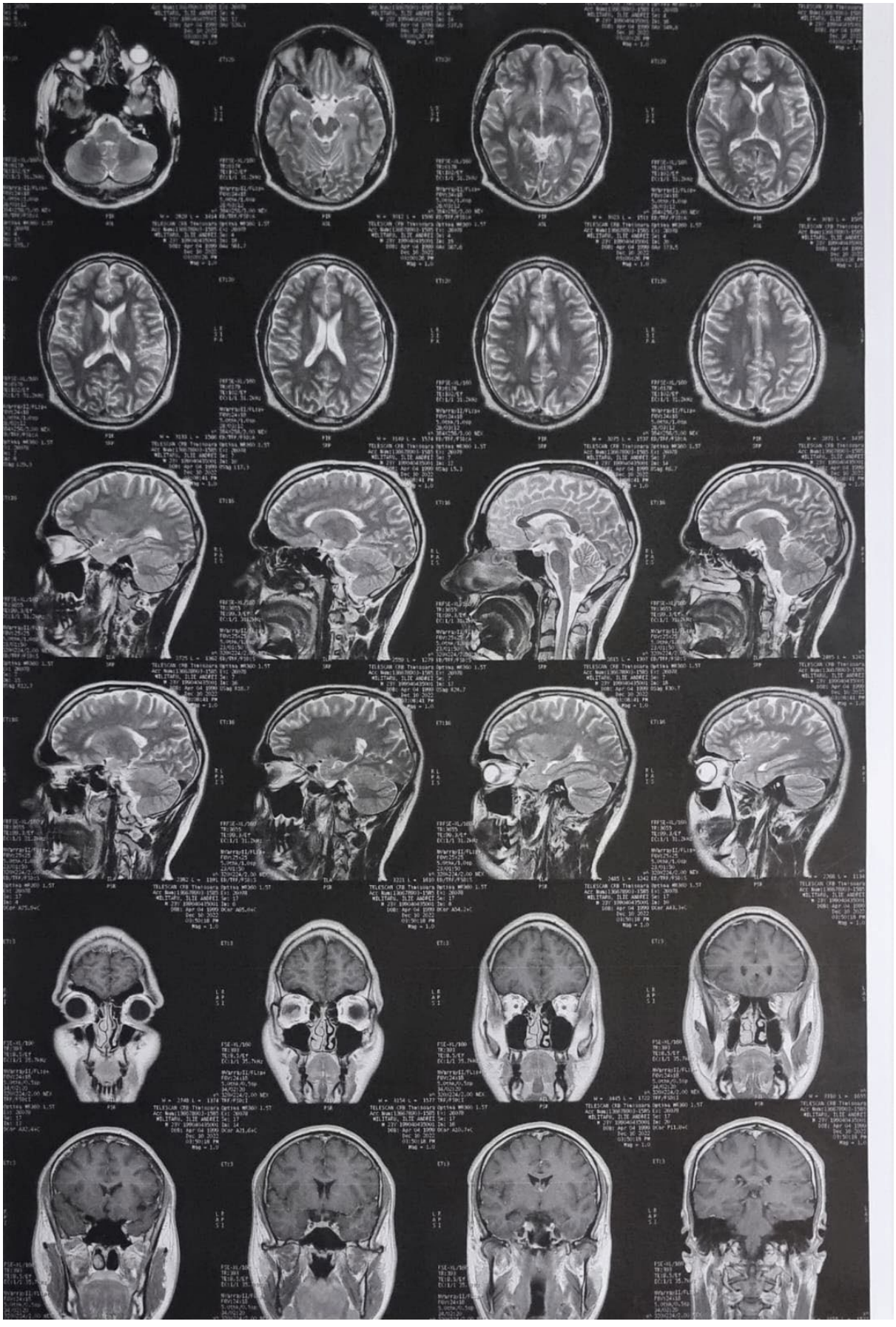
Overlays
Structure - None
AngioPlex - None

Comments

Doctor's Signature

Cirrus
SW Ver: 10.0.0.14618
Copyright 2016
Carl Zeiss Meditec, Inc
All Rights Reserved





REGINA MARIA
REȚEAUA PRIVATĂ DE SĂNĂTATE

RAPORT MEDICAL

Profil	NEABONAT	**Numar registru**	5944372
Nume pacient	Militaru Ilie Andrei	**Recomandat de**	HAIDUC ANITA-EMESE
Varsta la consult	23 ani, 8 luni	**Consultat de**	Dr.VIRDOL MIHAELA
Cod pacient	203413459	**Data**	10.12.2022 14:31
CNP	1990404350017	**Urgenta Imagistica**	NU

Servicii efectuate

RMN cerebral+orbite nativ si cu substanta de contrast

IRM orbite, N +SDC:
IRM cerebral, N+SDC:

Intraocular glob drept, este evidenta o formatiune lenticulata (13 mm LL/ 6,7 mm AP/ 10 mm CC), situata infero-intern papilei nervului optic, in hipersemnal spontan T1, hiposemnal T2 moderat, cu discreta hipercaptare, placata coroidian, fara depasirea peretelui globului ocular- in observatie melanom coroidian.
Asociaza infero-extern o mica arie de hemoragie, necaptanta- in observatie mic hematom coroidian drept asociat.
Glob ocular stang fara modificari patologice de semnal.
Fara asimetrii sau modificari patologice de semnal in musculatura orbitei bilateral.
Nervi optici fara asimetrii.
Glande lacrimale fara asimetrii.
Canal lacrimal fara asimetrii.

Minima inflamatie a mucoasei etmoidale si maxilare.
Intracerebral intranevraxial nu sunt evidente leziuni focale cu caracter patologic. Fine dilatari de spatii perivasculare Virchow Robin supratentorial bilateral.
Fara captari patologice de SDC intracerebral.
Ventriculi cerebrali simetrici la linia mediana, cu talie normala.
Jonctiune cranio-spinala libera.
Ax vascular cerebral arterial cu semnal de flux rapid.

Concluzii:
Intraocular glob drept, este evidenta o formatiune lenticulata (13 mm LL/ 6,7 mm AP/ 10 mm CC), situata infero-intern papilei nervului optic, placata coroidian, fara depasirea peretelui globului ocular- in observatie melanom coroidian.
Asociaza mic hematom coroidian drept.
Fara determinari secundare cerebrale evidente IRM.

Recomandari De coroborat cu inv. dedicata angiofluorografie cu SDC specific.

Dr.VIRDOL MIHAELA

